EFFECT OF DISTANCE BETWEEN ONE PIECE IMPLANTS ON CRESTAL BONE RESORPTION

S. FANALI¹, F. CARINCI², I. ZOLLINO², G. BRUNELLI³, R. MONGUZZI²

¹Department of Oral Science, Nano and Biotechnology, University "G. D'Annunzio", Chieti, Italy ²Department of D.M.C.C.C., Section of Maxillofacial and Plastic Surgery, University of Ferrara, Ferrara, Italy ³Department of Dentistry and Maxillofacial Surgery, Don Orione Institute, Bergamo, Italy

One-piece implants became incorporate the trans-mucosal abutment facing the soft tissues as an integral part of the implant. The interface between the trans-mucosal component and the implant is generally located in the neighbourhood of the alveolar bone level. One-piece implant are usually welded together and immediately loaded. Since no report is available on the effect of distance between implants on clinical outcome, a retrospective study was performed. Nineteen patients (10 females and 9 males) with a median age of 62 years (min-max 43-80) were enrolled. The mean follow-up was 7 months. A total of 176 one-piece implants (Diamond, BIOIMPLANT, Milan, Italy) were inserted. Among them 11 failed (i.e. survival rate – SVR = 93.75). The remaining 165 were studied as regard peri-implant bone resorption. Since 4 fixtures have a crestal bone resorption higher than 1.5 mm, the success rate (SCR) was 97.57. Log rank testing was used to compare success curves. Statistical analysis demonstrated that an average distance between fixtures of about 2 mm does not determine an higher crestal bone resorption when one-piece implants are used. In conclusion one-piece implants are reliable devices for oral rehabilitation and distance between fixtures of about 2 mm does not determine an higher crestal bone resorption.

Soft tissue esthetics, along with osseointegration, are important factors for successful implant treatment. During the treatment procedure, minimal soft tissue intervention has been advocated for obtaining optimal soft tissue integration. Thus, it would be desirable not to manipulate the soft tissue at the implants during and after initial healing, as such intervention may disrupt the soft tissue seal. Abutment connection in the 2-stage treatment procedure requires a second surgical intervention involving the soft tissue and, in addition, the procedure generally involves use of healing abutments that are removed after soft tissue healing. The replacement of healing abutments with definitive abutments may result in disruption of the tissue at the implant-soft tissue interface (1).

The presence of a trans-mucosal component at two-piece implant systems can lead to intentional or unintentional disconnections of this abutment. Based on Hermann et al. (2) results, an unintentional abutment loosening will lead to a disruption of the soft tissue integration and to increased bone remodeling. It has also been shown that repeated intentional abutment disconnections and reconnections after alcoholic disinfection induces an apical repositioning of the soft tissues and marginal bone resorption (3). In contrast, a single shift of a healing abutment and replacement by a final abutment proved to induce no marginal bone remodeling (4).

Unavoidable issues of bone resorption and soft tissue remodeling following tooth extraction (5) have been proposed with the most significant bone resorption occurring in the first 3 months (6). This has been attributed to be predominantly due to the loss of bundle bone around the socket and the resorption of the external cortical plate in response to surgical trauma (5). Immediate implant placement in fresh extraction sockets have shown to limit this extent of the anticipated hard and soft tissue remodeling therefore, avoiding the need for augmentation procedures (7). Single implant crowns as immediate restorations both in and out of occlusion on implants placed in fresh extraction sockets have shown acceptable

Key words: One-piece, implant, fixture, welding, bone, immediate loading.

1

Corresponding author: Prof. Francesco Carinci, M.D Department of D.M.C.C.C Section of Maxillofacial and Plastic Surgery University of Ferrara Corso Giovecca 203, 44100 Ferrara ITALY E-mail: crc@unife.it Web: www.carinci.org Phone: +39.0532.455874 Fax: +39.0532.455876

2 (S)

prosthodontic and patient-satisfaction outcomes (8, 9).

Using experimental implants with either a one-piece or a two-piece design, Hermann et al. (10) showed significantly higher apical migration of the soft tissues and marginal bone resorption with two-piece implants, suggesting a role of the sub-gingival position of the abutment/implant interface (so-called microgap) on tissue remodeling in strong opposition with several animal studies (2, 3, 11) in which a soft tissue integration occurs at the abutment level. In another experiment of the same group (2) it was demonstrated that the size of the microgap between implants and abutments has little influence on marginal bone remodeling, whereas micromovements of the abutments induce a significant bone loss, independent of the microgap's size. This strongly suggests that the mechanical disruption of the soft tissue interface is of importance.

Another important variable for the aesthetic outcome is the distance between implants. Around dental fixtures exists a "biologic width" of few millimeters that have to be preserved in order to not have adverse effect on soft and hard tissues around implant (12).

Since one-piece implants became more and more popular and no report is available on the effect of the distance between implants on clinical outcome we perform a retrospective study.

MATERIALS AND METHODS

A) Study design/sample

To address the research purpose, the investigators designed a retrospective cohort study. The study population was composed of patients at the Dental Clinic, University of Chieti, Italy for evaluation and implant treatment by S.F. between January and December 2010.

Subjects were screened according to the following inclusion criteria: controlled oral hygiene and absence of any lesions in the oral cavity; in addition, the patients had to agree to participate in a post-operative check-up program.

The exclusion criteria were as follows: bruxists, smoking more than 20 cigarettes/day, consumption of alcohol higher than 2 glasses of wine per day, localized radiation therapy of the oral cavity, antitumor chemotherapy, liver, blood and kidney diseases, immunosupressed patients, patients taking corticosteroids, pregnant women, inflammatory and autoimmune diseases of the oral cavity.

B) Variables

Several variables are investigated: demographic (age and gender), anatomic (tooth site, distance between implants), implant (length and diameter), and prosthetic (welding procedure) variables.

The predictor of outcome is the peri-implant bone resorption. It is defined as implant success rate (SCR) and it is evaluated according to the absence of persisting peri-implant bone resorption greater than 1.5 mm during the first year of loading and 0.2 mm/years during the following years (13).

C) Data collection methods

Before surgery, radiographic examinations were done with the use of orthopantomographs and CT scans.

Peri-implant crestal bone levels were evaluated by the calibrated examination of orthopantomograph x-rays after surgery and at the end of the follow-up period. The measurements were carried out medially and distally to each implant, calculating the distance between the implant' neck and the most coronal point of contact between the bone and the implant. The bone level recorded just after the surgical insertion of the implant was the reference point for the following measurements. The measurement was rounded off to the nearest 0.1 mm. The radiographs were performed with a computer system (Gendex, KaVo ITALIA srl, Genova, Italia) and saved in uncompressed TIFF format for classification. Each file was processed with the Windows XP Professional operating system using Photoshop 7.0 (Adobe, San Jose, CA), and shown on a 17" SXGA TFT LCD display with a NVIDIA GÈ Force FX GO 5600, 64 MB video card (Acer Aspire 1703 SM-2.6). By knowing dimensions of the implant, it was possible to establish the distance from the medial and distal edges of the implant platform to the point of bone-implant contact (expressed in tenths of a millimeter) by doing a proportion.

The difference between the implant-abutment junction and the bone crestal level was defined as the Implant Abutment Junction (IAJ) and calculated at the time of operation and at the end of the follow-up. The delta IAJ is the difference between the IAJ at the last check-up and the IAJ recorded just after the operation. Delta IAJ medians were stratified according to the variables of interest.

D) Surgical protocol

All patients underwent the same surgical protocol. An antimicrobial prophylaxis was administered with 1g Amoxycillin twice daily for 5 days starting 1 hour before surgery. Local anesthesia was induced by infiltration with articaine/epinephrine and post-surgical analgesic treatment was performed with 100 mg Nimesulid twice daily for 3 days. Oral hygiene instructions were provided.

One-piece implants (Diamond, BIOIMPLANT, Milan, Italy) were inserted with a trans-mucosal approach. The implant neck was positioned at the alveolar crest level. Welding procedure was performed by using an intra-oral welding machine Dent Weld (Swiss & Wegman S.r.l., Ponte San Nicolò (PD) Italy) (fig 1 and 2). A provisional prosthesis was immediately provided and the final restoration was usually delivered within 8 weeks (fig 3). All patients were included in a strict hygiene recall.

E) Data analysis

Disease-specific survival curves were calculated according to the product-limit method (Kaplan-Meier algorithm) (14). Time zero was defined as the date of the implant's insertion. Implants which have a crestal bone resorption value lower then the cut-off value were included in the total number at risk of loss only up to the time of their last follow-up. Therefore, the SCR only changed when crestal bone resorption higher than the cut-off value occurred. The calculated SCR was the maximum estimate of the true success curve. Log rank testing was used to compare success curves, generated by stratifications for a variable of interest.

RESULTS

Nineteen patients (10 females and 9 males) with a median age of 62 years (min-max 43-80) have the inclusion criteria and were enrolled in the present study. The mean follow-up was 7 months.

A total of 176 one-piece implants (Diamond, BIOIMPLANT, Milan, Italy) were inserted, 83 in the maxilla and 93 in the mandible. Implants were inserted

to replace 55 incisors, 32 cuspids, 53 premolars and 36 molars. Implant' length was shorter than 13 mm, equal to 13 mm and longer than 13 mm in 40, 39 and 97 fixtures, respectively. Implant' diameter was narrower than 4 mm, equal to 4 mm and wider than 4 mm in 12, 97 and 67 fixtures, respectively. One hundred and thirty-eight implants were welded.

In 146 implants was calculated the distance between fixtures: the mean values was $3.9 \pm 1.8 \text{ mm} (\text{min/max } 1.1/10 \text{ mm})$. Distance between fixtures was lower than 3 mm in 49 fixtures (mean value = $2.3 \pm 0.4 \text{ mm}$, min/max 1.1/2.8 mm) and equal or wider than 3 mm the remaining 97 cases (mean value = $4.7 \pm 1.7 \text{ mm}$, min/max 3/10 mm).

Peri-implant crestal bone resorption was recorded

Table I. Output of Kaplan-Meier analysis calculated by using the SCR (i.e. crestal bone resorption around implant neck).

Variable	Log Rank	Degree of freedom	Level of significance p
Implant site	1.36	3	.7154
Maxilla/Manndible	.18	1	.6743
Implant length	1.53	2	.4661
Implant diameter	5.34	2	.0691
Welding	2.37	1	.1234
Distance between implants	3.17	1	.0752

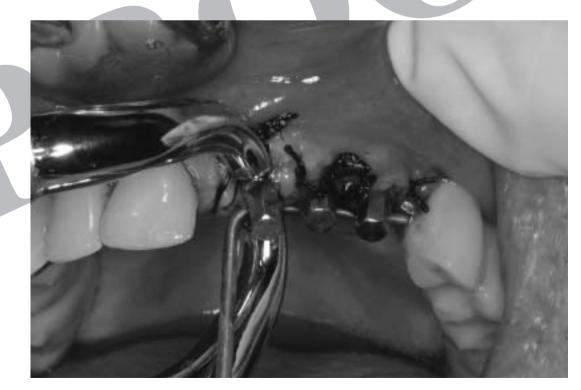

Fig. 1. The welding procedure.

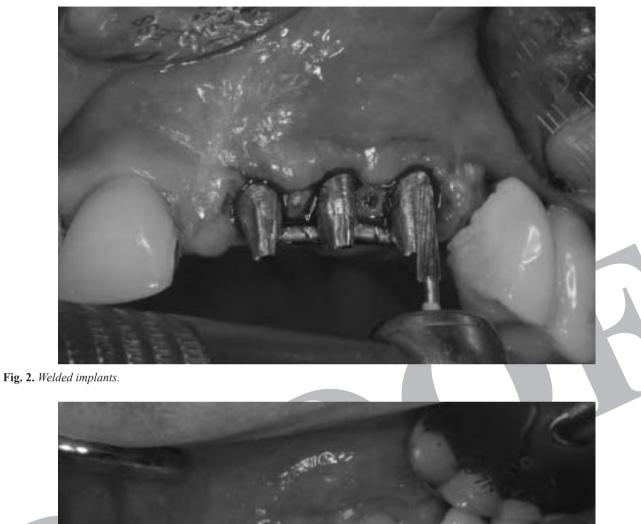

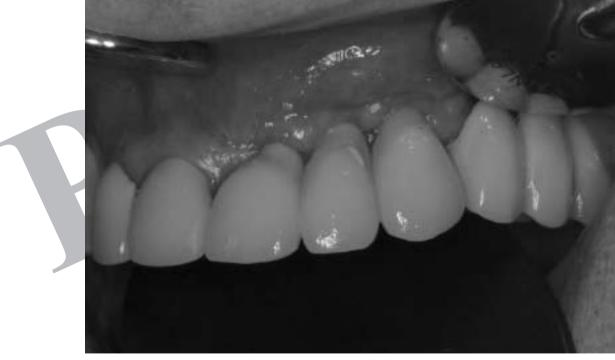

Fig. 3. The final prosthetic restoration.

in 165 implants and has a mean value of -0.1 \pm 0.7 mm (min/max -1.8/+2.1 mm). There was a bone regeneration around 65 implants (positive values).

Eleven implants were lost in the post-operative period (within 3 months), survival rate = 93.75.

Then peri-implant bone resorption (i.e. delta IAJ) was

used to investigate SCR in the remaining 165 implants.

Four fixtures have a crestal bone resorption greater than 1.5 mm (SCR = 97.57) and thus were used for statistical purpose.

Statistical analysis demonstrated that an average distance between fixtures of about 2 mm does not determine an higher crestal bone resorption when one-piece implants are used (Table 1).

DISCUSSION

The phenomenon of the establishment of a zone of "biological width" has been a challenging and demanding procedure for many years. In its most simplified form, biological width refers to the height of the junctional epithelium and connective tissue attachment, located between the base of the sulcus and the alveolar bone crest, and it is defined as the distance necessary for a healthy existence of bone and soft tissue from the most apical extent of a dental restoration (15-21).

Because the bone crest constitutes the base for the soft tissue, alterations in the peri-implant bone level will affect the position of the soft tissue margin, which in turn will have a significant impact on the aesthetic outcome of the implant therapy (22). The consequences of increased loss of peri-implant bone support have been reported with decreasing distance between the implant and the tooth (23). Furthermore based on the finding that the bone crest was more apically located at sites with <3 mm interimplant distance than at sites where the implants were standing >3 mm apart, Tarnow et al. (24) suggested that not only vertical bone loss but also lateral bone loss at implants could have an effect on the level of the bone crest between two implants. The bony support between a tooth and an implant or between two implants has been shown to be an important criterion in creating or preserving the papilla (21)((25)). For example, when the measurement from the interproximal coronal contact point to the crest of bone is 5 mm or less, the papilla is present almost 100% of the time (26). Tarnow et al., (1992)(24) reported a mean papillary height between two adjacent implants as 3.4 mm. One difficulty in maintaining or re-forming a papilla between two implants is that the biological width around an implant usually is located apical to the implant abutment connection. In the aesthetic zone, the distance from alveolar crest to the adjacent tooth cementoenamel junction should be 3-5 mm to achieve ideal implant localization (27) and appropriate space for the periimplant sulcus to form.

Previously our group demonstrated that adjacent 2piece implants inserted with a distance lower and higher than 1.8 mm have difference in crestal bone resorption (12). In addition it was demonstrated that 2-mm is a safe distance between implant and tooth if 2-piece reverse conical neck implants are used (28).

Here we demonstrated that one-piece implants are reliable devices for oral rehabilitation (since they have a SVR = 93.75 and a SCR = 97.57) and distance between fixtures of about 2 mm does not determine an higher crestal bone resorption.

ACKNOWLEDGMENT

This work was supported by FAR from the University of Ferrara (FC), Ferrara, Italy and by Don Orione Service s.r.l., Bergamo, Italy.

REFERENCES

- Finne K, Rompen E, Toljanic J. Prospective multicenter study of marginal bone level and soft tissue health of a one-piece implant after two years. J Prosthet Dent 2007; 97:S79-85.
- Hermann JS, Buser D, Schenk RK, Schoolfield JD, Cochran DL. Biologic Width around one- and two-piece titanium implants. Clin Oral Implants Res 2001; 12:559-71.
- Abrahamsson I, Berglundh T, Lindhe J. The mucosal barrier following abutment dis/reconnection. An experimental study in dogs. J Clin Periodontol 1997; 24: 568-72.
- Abrahamsson I, Berglundh T, Sekino S, Lindhe J. Tissue reactions to abutment shift: an experimental study in dogs. Clin Implant Dent Relat Res 2003; 5:82-8.
- Araujo MG, Lindhe J. Dimensional ridge alterations following tooth extraction. An experimental study in the dog. J Clin Periodontol 2005; 32:212-8.
- Schropp L, Wenzel A, Kostopoulos L, Karring T. Bone healing and soft tissue contour changes following singletooth extraction: a clinical and radiographic 12-month prospective study. Int J Periodontics Restorative Dent 2003; 23:313-23.
- Chen ST, Darby IB, Reynolds EC, Clement JG. Immediate implant placement postextraction without flap elevation. J Periodontol 2009; 80:163-72.
- Canullo L, Iurlaro G, Iannello G. Double-blind randomized controlled trial study on post-extraction immediately restored implants using the switching platform concept: soft tissue response. Preliminary report. Clinical Oral Implants Research 2009; 20:414-20.
- 9. De Rouck T, Collys K, Wyn I, Cosyn J. Instant provisionalization of immediate single-tooth implants is essential to optimize esthetic treatment outcome. Clin Oral

Implants Res 2009; 20:566-70.

- Hermann JS, Buser D, Schenk RK, Cochran DL. Crestal bone changes around titanium implants. A histometric evaluation of unloaded non-submerged and submerged implants in the canine mandible. J Periodontol 2000; 71: 1412-24.
- Abrahamsson I, Zitzmann NU, Berglundh T, Linder E, Wennerberg A, Lindhe J. The mucosal attachment to titanium implants with different surface characteristics: an experimental study in dogs. J Clin Periodontol 2002; 29: 448-55.
- Danza M, Zollino I, Avantaggiato A, Lucchese A, Carinci F. Distance between implants has a potential impact of crestal bone resorption. Saudi Dental Journal (in press).
- Albrektsson T, Zarb GA. Determinants of correct clinical reporting. Int J Prosthodont 1998; 11:517-21.
- Dawson-Saunders B, Trapp RG. Basic and Clinical Biostatistics. Norwalk: Appleton & Lange; 1994.
- Abdulazizal R, Wael G, Ahmed Z. Clinical biological width dimension around dentition of a selected Saudi population. Pakistan Oral and Dental Journal 2005; 25: 81-86.
- Berglundh T, Lindhe J. Dimension of the periimplant mucosa. Biological width revisited. Journal of Clinical Periodontology 1996; 23:971-73.
- Listgarten MA, Lang NP, Schroeder HE, Schroeder A. Periodontal tissues and their counterparts around endosseous implants. Clinical Oral Implants Research 1991; 2:1-19.
- Berglundh T, Lindhe J, Ericsson I, Marinello CP, Liljenberg
 B. The soft tissue barrier at implants and teeth. Clinical Oral Implants Research 1991; 2:81-90.
- 19. Schroeder A, van der Zypen E, Stich H, Sutter F. The reactions of bone, connective tissue, and epithelium to endosteal implants with titanium-sprayed surfaces. Journal of Maxillofacial Surgery 1981; 9:15-25.

- Grunder U. Stability of the mucosal topography around single-tooth implants and adjacent teeth:1-year results. The International Journal of Periodontics & Restorative Dentistry 2000; 20:11-17.
- Choquet V, Hermans M, Adriaenssens P, Daelemans P, Tarnow DP, Malevez C. Clinical and radiographic evaluation of the papilla levela djacent to single-tooth dental implants. A retrospective study in the maxillary anterior region. Journal of Periodontology 2001; 72:1364-71.
- Cardaropoli G, Wennstrom JL, Lekholm U. Peri-implant one alterations in relation to inter-unit distances. A 3-years retrospective study. Clinical Oral Implants Research 2003; 14:430-36.
- Esposito M, Ekestubbe A, Grondahl K. Radiological evaluation of marginal bone loss at tooth surfaces facing single Branemark implants. Clinical Oral Implants Research 1993:151-57.
- Tarnow DP, Magner AW, Fletcher P. The effect of the distance from the contact point to the crest of bone on the presence or absence of the interproximal dental papilla. Journal of Periodontology 1992; 63:995-96.
- Hartman GA, Cochran DL. Initial implant position determines the magnitude of crestal bone remodeling. Journal of Periodontology 2004; 75:572-77.
- Garber DA, Salama MA, Salama H. Immediate total tooth replacement. Compend Contin Educ Dent 2001; 22:210-16, 18.
- Tarnow D, Elian N, Fletcher P, Froum S, Magner A, Cho SC, Salama M, Salama H, Garber DA. Vertical distance from the crest of bone to the height of the interproximal papilla between adjacent implants. Journal of Periodontology 2003; 74:1785-88.
- Danza M, Zollino I, Avantaggiato A, Carinci F. Effect of implant-tooth distance on crestal bone resorption. J Osteol Biomat 2010; 1:167-73.